



The body wants to heal, let's work with it.

## Upper Socket Graft Case Study

1. Buccal volume loss on healing.
2. Loss of volume.
3. Site curetted , palatal granulation kept to replace over graft.
4. Site grafted with ethoss®.
5. Site opened at 12 weeks , new hard tissue to place Implant.
6. Defect from implant loss.
7. Grafted with ethoss®.
8. Implant placed at 12 weeks.

Case by Dr. Peter Fairbairn

Scarsdale Dental Clinic



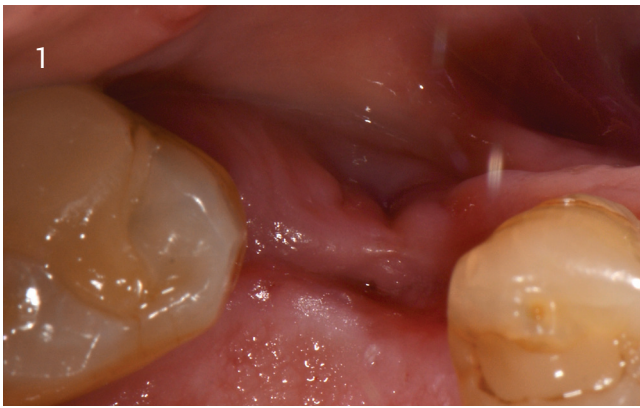

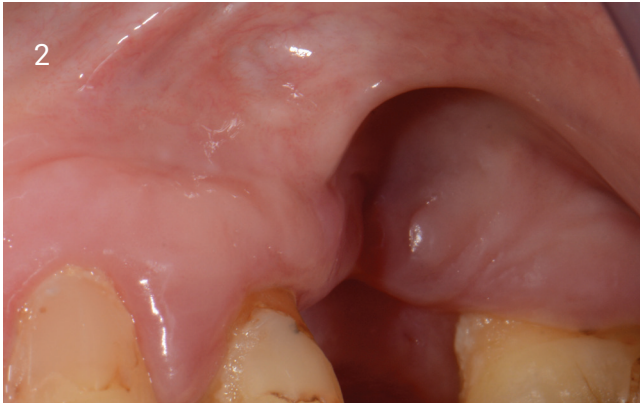

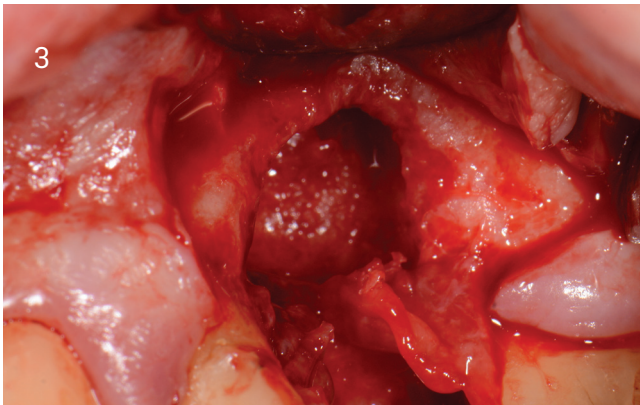

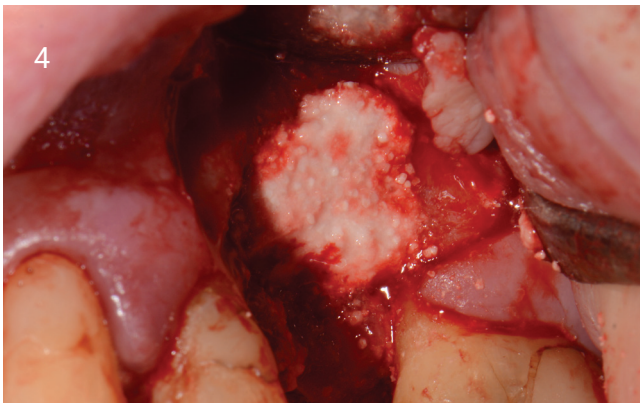

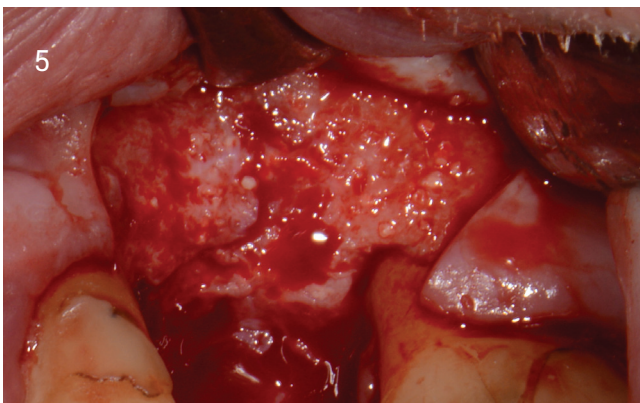

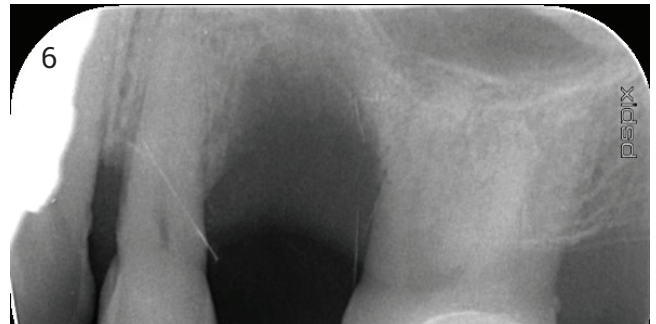

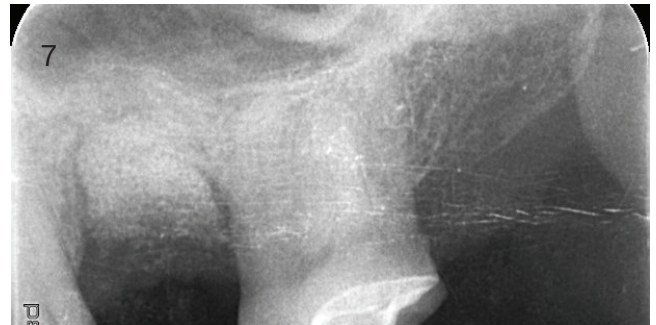

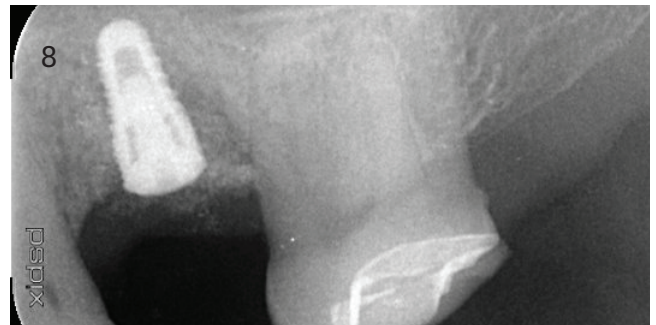

A biphasic matrix for true bone regeneration.  
Built in membrane function, high graft stability.

**Regenamed Ltd**

8 Ryefield Court, Silsden, BD20 0DL  
www.ethoss.co • info@ethoss.co