









## **ethOss**®

The body wants to heal, let's work with it.

## Sinus Lateral Case Study

- 1. Original Site.
- 2. Site exposed.
- 3. Lateral window using DASK system.
- 4. Lateral window.
- 5. Implant placed, window sealed with ethoss®.
- 6. Initial Radiograph.
- 7. Radiograph at 1 year.

Case by Dr. Peter Fairbairn, Scarsdale Dental Aesthetic & Implant Clinic





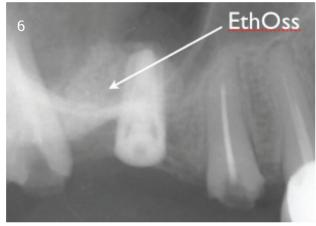

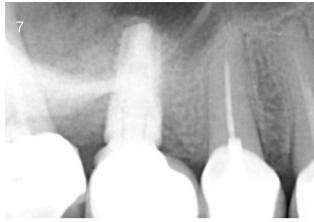

A biphasic matrix for true bone regeneration. Built in membrane function, high graft stability.

> Regenamed Ltd 8 Ryefield Court, Silsden, BD20 0DL www.ethoss.co • info@ethoss.co